

Impact Factor: 3.4546 (UIF) DRJI Value: 5.9 (B+)

# Expression of P 16 ink4a in basal like triple negative breast carcinoma in Sudanese women

# ISLAM ELDAW JAD ALMULA ALRADI

Faculty of Medical Laboratories Science Al-Neelain University, Sudan

## Dr. AGEEB MOHAMMED HASSAN ABEDELLAH

MD Pathology

Assistant Professor, Sudan International University

# NADA SALIH SALIH OSMAN

Senior of Histopathology Department of Radiation And Isotope, Khartoum

#### Abstract:

Basal-like breast carcinoma (BLBC) has attracted considerable attention over the past few years. It has been suggested that tumors expressing basal markers have a more aggressive clinical behavior. However, a molecular basis for this disease remains unclear, and it lacks currently used therapeutic targets. Therefore developing a novel treatment strategy is crucial for improving the prognosis.

The aim of this study was to characterize the immunohistochemical (IHC) expression of p16 in patients with BLBC compared with non-BLBC.

Methods: A total of 30 cases of formalin –fixed – paraffin embedded blocks of Sudanese female with breast cancer with different grades were selected from archive of radiation and isotope center-Khartoum records, department of histopathology (Sudan).

Result: fifteen categorized as BLBC versus fifteen non – basal. Distant metastasis developed in (62% p. value 0.57) of cases of BLBC.

P16 had significant correlation moderate expression in triple negative breast carcinoma (p. value 0.003).

Conclusion: the expression of p 16 and histological grade showed moderate significant difference in breast cancer with p.value 0.003

**Key words:** Expression of P 16 ink4a, basal like triple negative breast carcinoma, Sudanese women

## INTRODUCTION:

Breast cancer (BC) is a common malignant neoplasm comprising a large heterogeneous group of cancers with variable histological type, biological and clinical characteristics (Al-Moundhri, et a, 2003).[1]

Registrations of breast cancer in Sudan (1068) in 2010, (1036) in 2011 representing 16% of total patients and (1242) in 2012 representing 17% of total patients according to radiation and isotope center-Khartoum records (RICK, 2013).[2]

Prognostic factors of breast cancer include tumor size, lymph node stage, tumor grade; tumor type and vascular lymphatic invasion (David, 2006)[3].

Immunohistochemical studies in sporadic cancers have lead to identification of novel targets with roles in diagnosis, prognostic and therapeutics. Examples include hormones (e.g. estrogen receptor) and tumor-specific oncogene products (e.g., HER-2) (Salmon, et al, 2001).

There is no consensus on how to define basal-like breast carcinoma (BLBC) based on immunohistochemistry. The majority of BLBCs lack the expression of ER, PR, and HER2 protein overexpression [4, 5, 6] The prevalence of BLBC ranges from 7.5% to 36.7% of breast cancer cases in different patient cohorts [7, 8, 9,10–20]. These tumours were predominantly grade-3, displaying a high mitotic count, tumour necrosis, pushing margin of invasion, stromal lymphocytic

response, high rates of nuclear pleomorphism, and a lack of tubule formation [21–23].

The cyclin-dependent kinase inhibitor-2A gene (p16INK4a), located within the CDKN2A locus, is a strong and specific inhibitor of the progression through the G1 phase of the cell cycle by preventing phosphorylation of Rb protein [24]and is considered a major tumour suppressor gene. The inactivation of p16 seems a crucial event in the development of several human tumours [25]. Hui et al [26] demonstrated an inverse relationship between p16INK4a and ER mRNA levels in cell lines and primary breast cancers, suggesting that p16INK4a inactivation by hypermethylation and overexpression is a marker of poor prognosis.

Similarly, Milde-Langosch et al [27] have described high P16 INK4a reactivity (both nuclear and cytoplasmic) as indicative of more undifferentiated phenotype in mammary carcinoma.

# MATERIAL AND METHOD:

This is non – interventional descriptive case study received from the radiation and isotope – center Khartoum. ALL 30 cases previously diagnosed as breast carcinoma.

The immunohistochemical procedure was done as follows: Sections (3µm) from formalin-fixed, paraffin-embedded tumors was cut and mounted onto salinized slides (Fisher brand). Following deparaffinization in xylene, slides were rehydrated through a graded series of alcohol and were placed in running water. Samples were steamed for antigen retrieval for p 16 using PT link. Briefly, slides were placed in slide tank containing enough sodium citrate buffer (pH 9.0) to cover the sections, then were boiled at high Temp for 20 minutes then were allow sections to cool at RT. Endogenous peroxidase activity was blocked with 3% hydrogen peroxidase and

methanol for 10 minutes, then Slides were incubated with 100-200 µl of primary antibodies for 20 min at room temperature in a moisture chamber, and then were rinsed in Phosphate buffer saline. The primary antibody p 16, (monoclonal) was ready to use (Thermo). After washing with PBS for 3 min, binding of antibodies were detected by incubating for 20 minutes with dextran labeled polymer (Thermo kit). Finally, the sections were washed in three changes of PBS, followed by adding 3, 3 diaminobenzidine tetra hydrochloride (DAB) as a chromogen to produce the characteristic brown stain for the visualization of the antibody/enzyme complex for up to 5 min. Slides were counterstained with haematoxylin. For each run of staining, positive and negative control slides were also prepared. The control slides contained the antigen investigation and the negative control slides were prepared from the same tissue block, but were incubated with PBS instead of the primary antibody. Each slide was evaluated with investigator.

Positive p 16 staining will be identified in form of brown nuclear staining.

The obtained results and variable were arranged in standard master sheet, then were entered a computer program SPSS and analyzed.

## RESULTS INTERPRETATION:

Result obtained were detected by researcher and confirmed by experienced histopathologist.

The data were analyzed using version 16 SPSS computer program: frequencies, mean and chi square correlation were calculated.

#### RESULT:

The total number was 30 cases with different grade of breast carcinoma, they occur at moderately, but significantly in triple negative breast carcinoma figure (1). Although we found higher proportion of grade iii in basal like phenotype (40%) figure (2), this difference was not statistically significant (p=0.12)

In The diagnosis invasive ductal carcinoma represent (84%) from all type of breast carcinoma, figure (3).

There were no statistical significant regarding metastasis (p=0.57) figure (4).

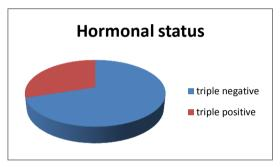

Figure (1) Correlation between p16 and Hormonal status P value: 0.003

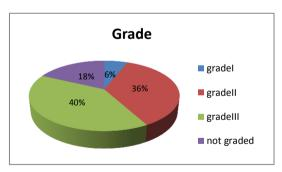

Figure (2): Correlation between p16 and Tumor grade P.value:0.12

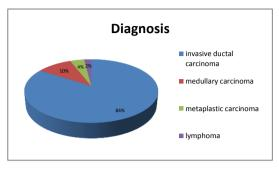

Figure (3): Correlation between p16 and Tumor metastasis P.value:0.57

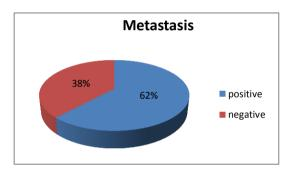

Figure (4)

#### DISCUSSION:

Basal —like tumours are gaining an increasing amount of attention in part to recognition as distinct entity, but most importantly owing to the overall poor prognosis that the diagnosis indicates.

Although no strong data is available, significant increase of the disease is noticed in Sudan. In this study the expression of p16 in 30 cases of breast carcinoma was evaluated the predictive value of the labeling index by p16 has special importance in the types of cancer in which it was poor prognosis. There are numerous studies that analyze this predictive value in carcinoma of the breast, although there is great variability of results. Our study found that there is no

significant correlation with diagnosis, metastasis p.value0.57 and tumor grade p.value 0.12. while there was significant correlation with triple negative breast carcinoma p.value 0.003 this finding is similar finding of Bohn et al [53] found a strong positive reaction with p16 antibody in 16 out of (89%) basal cases. The propose p16 as biomarker for identification of truly basal-like cancer and raise the possibility that triple – negative breast cancer with cytokertin, and p16 co-expression may adequate identify these tumours and serve as potential diagnostic / prognostic biomarker.

## **CONCLUSION:**

BLBC are distinct clinical and pathological group represent about (84%) of grade -3 invasive ductal carcinoma. they show metastasis representing about (64%) of cases. p16 is frequent occurrence in these cancer and play a role in the poor outcome.

#### REFERENCES:

- 1. Al-Moundhri M and Nirmala V.2003. Significance of p53, Bcl-2 and Her-2/neu protein expression in Omani Arab females with breast cancer. Pathology and Oncology Research, 9, 4. P 226-231.
- 2. Radiation and Isotopes Center- Khartoum Records, Ministry of health. 2013.
- 3. David J.2006. Breast cancer. 2nd edition. Winshester. 210-211.
- 4. Abd El-Rehim DM, Ball G, Pinder SE, Rakha E, Paish C, Robertson JF, Macmillan D, Blamey RW and Ellis IO (2005) High-throughput
- 5. Abd El-Rehim DM, Pinder SE, Paish CE, Bell J, Blamey RW, Robertson JF, Nicholson RI and Ellis IO (2004)

- Expression of luminal and basal cytokeratins in human breast carcinoma J Pathol 203661–71 DOI: 10.1002/path.1559PMID: 15141381
- 6. Nielsen TO, Hsu FD, Jensen K, Cheang M, Karaca G, Hu Z, Hernandez-Boussard T, Livasy C, Cowan D, Dressler L, Akslen LA, Ragaz J, Gown AM, Gilks CB, van de Rijn M and Perou CM (2004) Immunohistochemical and clinical characterization of the basal-like subtype of invasive breast carcinoma Clin Cancer Res 105367–74 DOI: 10.1158/1078-0432.CCR-04-0220PMID: 15328174
- 7. Sorlie T, Perou CM, Tibshirani R, Aas T, Geisler S, Johnsen H, Hastie T, Eisen MB, van de Rijn M, Jeffrey SS, Thorsen T, Quist H, Matese JC, Brown PO, Botstein D, Lønning PE and Børresen-Dale AL (2001) Gene expression patterns of breast carcinomas
- 8. Munjal K, Ambaye A, Evans M, Mitchell J, Nandedkar S and Cooper K (2009) Immunohistochemical analysis of ER, PR, Her2 and CK5/6 in infiltrative breast carcinomas in Indian patients Asian Pacific J Cancer Prev 10773–8 PMID: 20104967
- 9. Sorlie T, Tibshirani R, Parker J, Hastie T, Marron JS, Nobel A, Deng S, Johnsen H, Pesich R, Geisler S, Demeter J, Perou CM, Lønning PE, Brown PO, Børresen-Dale AL and Botstein D (2003) Repeated observation of breast tumour subtypes in independent gene expression data sets Proc Natl Acad Sci USA 1008418–23 DOI: 10.1073/pnas.0932692100PMID: 12829800
- 10. Carey LA, Perou CM, Livasy CA, Dressler LG, Cowan D, Conway K, Karaca G, Troester MA, Tse CK, Edmiston S, Deming SL, Geradts J, Cheang MC, Nielsen TO, Moorman PG, Earp HS and Millikan RC (2006) Race, breast cancer subtypes, and survival in the Carolina Breast Cancer Study JAMA 2952492–502 DOI: 10.1001/jama.295.21.2492PMID: 16757721

- 11. Hu Z, Fan C, Oh DS, Marron JS, He X, Qaqish BF, Livasy C, Carey LA, Reynolds E, Dressler L, Nobel A, Parker J, Ewend MG, Sawyer LR, Wu J, Liu Y, Nanda R, Tretiakova M, Ruiz Orrico A, Dreher D, Palazzo JP, Perreard L, Nelson E, Mone M, Hansen H, Mullins M, Quackenbush JF, Ellis MJ, Olopade OI, Bernard PS and Perou CM (2006) The molecular portraits of breast tumour are conserved across microarray platforms BMC Genomics 796 DOI: 10.1186/1471-2164-7-96PMID: 16643655PMCID: 1468408
- 12. Kim MJ, Ro JY, Ahn SH, Kim HH, Kim SB and Gong G (2006) Clinicopathologic significance of the basal-like subtype of breast cancer: a comparison with hormone receptor and Her2/neu-overexpressing phenotypes Hum Pathol 371217–26 DOI: 10.1016humpath.2006.04.015PMID: 16938528
- 13. Perreard L, Fan C, Quackenbush JF, Mullins M, Gauthier NP, Nelson E, Mone M, Hansen H, Buys SS, Rasmussen K, Orrico AR, Dreher D, Walters R, Parker J, Hu Z, He X, Palazzo JP, Olopade OI, Szabo A, Perou CM and Bernard PS (2006) Classification and risk stratification of invasive breast carcinomas using a real-time quantitative RT-PCR assay Breast Cancer Res 8R23 DOI: 10.1186/bcr1399PMID: 16626501PMCID: 1557722
- 14. Langerød A, Zhao H, Borgan Ø, Nesland JM, Bukholm IR, Ikdahl T, Kåresen R, Børresen-Dale AL and Jeffrey SS (2007) TP53 muta-tion status and gene expression profiles are powerful prognostic markers of breast cancer Breast Cancer Res 9R30 DOI: 10.1186/bcr1675PMCID: 1929092
- 15. Yang XR, Sherman ME, Rimm DL, Lissowska J, Brinton LA, Peplonska B, Hewitt SM, Anderson WF, Szeszenia-Dabrowska N, Bardin-Mikolajczak A, Zatonski W, Cartun R, Mandich D, Rymkiewicz G, Ligaj M, Lukaszek

- S, Kordek R and García-Closas M (2007) Differ-ences in risk factors for breast cancer molecular subtypes in a population-based study Cancer Epidemiol Biomarkers Prev 16439–43 DOI: 10.1158/1055-9965.EPI-06-0806PMID: 17372238
- 16. Millikan RC, Newman B, Tse CK, Moorman PG, Conway K, Dressler LG, Smith LV, Labbok MH, Geradts J, Bensen JT, Jackson S, Nyante S, Livasy C, Carey L, Earp HS and Perou CM (2008) Epidemiology of basal-like breast cancer Breast Cancer Res Treat 109123–39 DOI: 10.1007/s10549-007-9632-6PMCID: 2443103
- 17. Huo D, Ikpatt F, Khramtsov A, Dangou JM, Nanda R, Dignam J. Zhang B. Grushko T. Zhang C. Oluwasola O. Malaka D, Malami S, Odetunde A, Adeoye AO, Iyare F, Falusi A, Perou CM and Olopade OI (2009) Population differences in breast cancer: survey in indigenous African women reveals over-representation of triple-negative Clin Ţ Oncol 274515 - 21DOI: breast cancer 10.1200/JCO.2008.19.6873PMID: 19704069PMCID: 2754904
- 18. Rakha EA, Elsheikh SE, Aleskandarany MA, Habashi HO, Green AR, Powe DG, El-Sayed ME, Benhasouna A, Brunet JS, Akslen LA, Evans AJ, Blamey R, Reis-Filho JS, Foulkes WD and Ellis IO (2009) Triple-negative breast cancer: distinguishing between basal and non basal subtypes Clin Cancer Res 152302–10 DOI: 10.1158/1078-0432.CCR-08-2132PMID: 19318481
- 19. Toft DJ and Cryns VL (2011) Minireview: basal-like breast cancer: from molecular profiles to targeted therapiesMol Endocrinol 25199–211 DOI: 10.1210/me.2010-0164PMCID: 3035993
- 20. Cakir A, Gonul I and Uluoglu O (2012) A comprehensive morphological study for basal-like breast carcinomas

- with comparison to non basal-like carcinomas Diagnostic Pathol 7 145 DOI: 10.1186/1746-1596-7-145
- 21. Fulford LG, Easton DF, Reis-Filho JS, Sofronis A, Gillett CE, Lakhani SR and Hanby A (2006) Specific morphological features predictive for the basal phenotype in grade-3 invasive ductal carcinoma of breast Histopathology 4922–34 DOI: 10.1111/j.1365-2559.2006.02453.xPMID: 16842243
- 22. Livasy CA, Karaca G, Nanda R, Tretiakova MS, Olopade OI, Moore DT and Perou CM (2006) Phenotypic evaluation of the basal-like subtype of invasive breast carcinoma Mod Pathol 19264–71 DOI: 10.1038/modpathol.3800528
- 23. Rakha EA, Putti TC, Abd El-Rehim DM, Paish C, Green AR, Powe DG, Lee AH, Robertson JF and Ellis IO (2006) Morphological and immunophenotypic analysis of breast carcinomas with basal and myoepithelial differentiation J Pathol 208495–506 DOI: 10.1002/path.1916PMID: 16429394
- 24. Sherr CJ (1996) Cancer cell cycles Science 2741672–77 DOI: 10.1126/science.274.5293.1672PMID: 8939849
- 25. Ruas M and Peters G (1998) The p16INK4a/CDKN2A tumour suppressor and its relatives Biochim Biophys Acta 1378115–77 PMID: 9823374
- 26. Hui R, Macmillan RD, Kenny FS, Musgrove EA, Blamey RW, Nicholson RI, Robertson JF and Sutherland RL (2000) INK4a gene expression and methylation in primary breast cancer: overexpression of p16INK4a messenger RNA is a marker of poor prog-nosis Clin Cancer Res 62777–87 PMID: 10914724
- 27. Milde-Langosch K, Bamberger AM, Rieck G, Kelp B and Loning T (2001) Overexpression of the p16 cell cycle inhibitor in breast cancer is associated with a more

- malignant phenotype Breast Cancer Res Treat 6761–70 DOI: 10.1023/A:1010623308275PMID: 11518467
- 28. Munjal K, Ambaye A, Evans M, Mitchell J, Nandedkar S and Cooper K (2009) Immunohistochemical analysis of ER, PR, Her2 and CK5/6 in infiltrative breast carcinomas in Indian patients Asian Pacific J Cancer Prev 10773–8 PMID: 20104967
- 29. Matese JC, Brown PO, Botstein D, Lønning PE and Børresen-Dale AL (2001) Gene expression patterns of breast carcinomas distinguish tumour subclasses with clinical implications Proc Natl Acad Sci USA 9810869–74 DOI: 10.1073/pnas.191367098 PMCID: 58566
- 30. J, Gown AM, Gilks CB, van de Rijn M and Perou CM (2004) Immunohistochemical and clinical characterization of the basal-like subtype of invasive breast carcinoma Clin Cancer Res 105367–74 DOI: 10.1158/1078-0432.CCR-04-0220PMID: 15328174
- 31. Slamon DJ, Leyland-Jones B, Shak S.2001.Use of chemotherapy plus a monoclonal antibody against HER2 for metastatic breast cancer that overexpresses HER2. N J. 344. 783-792.
- 32. Yi Lu, Jun Zhang, Derrick J. Beech, Linda K. Myers, and Lisa K. Jennings. 2003. p16 down regulates VEGF and inhibits angiogenesis in breast cancer cells. Cancer therapy, 143-151.
- 33. Bancroft J D, Gamble M. Theory and practice of histological techniques. 5th ed. Churchil Livingstone: London .2001.877-897.
- 34. Allred 1993; Battifora et al. 1993; Esteban et al. 1994a). Allred DC (1993) Shouldimmunohistochemical examination replacebiochemical hormone receptor assays in breast cancer? AmJClinPathol 99:1–3