Impact Factor: 3.4546 (UIF) DRJI Value: 5.9 (B+)



Case report:

Congenital Cystic Adenomatoid Malformation (CCAM): Two Rare Cases Report in Sudanese Children

OMER SAEED MAGZOUB, MD¹ Senior Pediatrician and Former Assistant Professor of Paediatrics Child Health, Nile College, Khartoum, Sudan ELSHARIF AHMED BAZIE MD Assistant Professor of Paediatrics and Child Health Faculty of Medicine, University of Al-Imam Al-Mahadi White Nile State, Sudan SAHAR AL-TAYEB, MBBS SAMAH MOHAMMED MBBS House-officers, Ahmed Gassim Specialized Children Hospital Khartoum, Sudan

Abstract:

We here report a rare case of congenital cystic adenamatoid malformation [CCAM]. The first case presented early in the neonatal period with unilateral lung cysts and have favorable outcome. The second case present at 2months of age with bilateral congenital lung cyst.

Key words: Congenital cystic adenomatoid malformations (CCAM), Sudanese children

 $^{^1}$ Corresponding author: omagzoub@hotmail.com

CASE REPORT (1):

An Eleven days male baby delivered at term by vaginal delivery at home. He cried immediately and breast fed same day. He was of average weight. The baby developed shortness of breath on the 11th day associated with severe respiratory distress. His mother was 24 years old and had malaria at 5th month of pregnancy with treatment. The elder two siblings were died, first at 7 years of age following accidental head trauma and the second at early infancy with diarrhoeal disease.

On examination: he was ill with severe respiratory distress. He was afebrile. His vitals were as follows: RR 78/min, HR 136/min, temperature 36.2C and oxygen saturation 88% at room air. His weight and length were average. Chest examination showed signs of respiratory distress with decreased air entry bilaterally but the right side < left side without any added sounds. Immediately, the baby admitted to HDU and put on O_2 , antibiotics, NPO and IV fluids.

His CBC and renal function tests were normal. Blood film for malaria was negative. Chest X-ray (case1) showed. CT scan (case 1) of the chest showed right lower lobe cystic adenamatoid malformation (CCAM), mediastinal shift to the left side and decreased lung volume in the left side (90% \downarrow). The baby underwent surgical operation and connected to mechanical ventilator for 8 days. (case 1 post operative photo & x ray).

CASE REPORT (2):

A 2 months old male baby delivered by SVD at term at hospital but cried after a while and discharged home after 2 hours. 3 weeks ago he developed cough, shortness of breath and high grade fever with hospital admission for 8 days and minimal improvement then referred to our hospital with fever and

respiratory distress. He is the first baby for a consanguous parents. His mother is 20 years old and father is 32 years. The pregnancy complicated by fever and skin rash in the last trimester. He is not vaccinated.

On examination: he was ill with respiratory distress (case 2) and febrile. His vitals were as follows: RR 60/min, PR 108/min, temperature 37,9C and oxygen saturation 85% at room air. His length and head circumference are within normal limits but weight is below average. Chest examination showed signs of respiratory distress with decreased air entry in the right side of the chest with no added sounds. The baby admitted to HDU and put on O_2 , antibiotics, antipyretics and IV fluids with minimal improvement.

The CBC showed Hb of 10 gm/dl, TWBC 27,000 and platelets 355,000. His renal function tests and electrolytes are normal. Blood Film For Malaria (BFFM) is negative. Chest Xray (case 2) showed right side opacity involving all the Rt lung field. CT scan chest (case 2) revealed bilateral cystic adenamatoid malformation (CCAM) mostly type I on the right side with bilateral superadded infection.

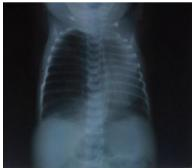

Case 1: Chest x ray (pre-operative)

Case 1: chest x ray (post operative)

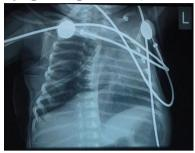

Case 1: CT scan chest

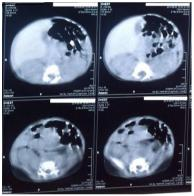

Case 1: post-operative with chest tube

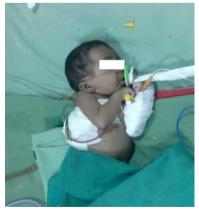

EUROPEAN ACADEMIC RESEARCH - Vol. V, Issue 9 / December 2017

Case (2): sub-costal recession

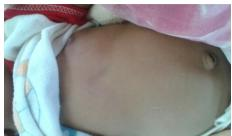

Case 2: Chest X-ray

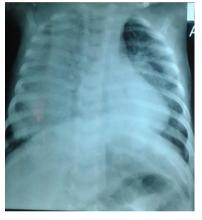

Case 2: Chest CT scan

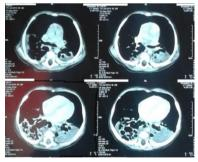

DISCUSSION

airway malformation Congenital pulmonary (CPAM). previously known congenital cvstic adenomatoid \mathbf{as} malformation (CCAM), is a rare developmental anomaly of the lower respiratory tract [1-5]. Affected patients may present with respiratory distress in the newborn period or may remain asymptomatic until later in life. Many cases are now detected by routine prenatal ultrasound examination.

Data from large population registries suggest an incidence of congenital lung cysts in the range of 1 per 8300 to 35,000 live births [5]. Large-cyst subtypes account for about 70 percent of CPAMs, or 2 to 8 per 100,000 live births.

CPAMs occur sporadically. Their formation is not related to maternal factors such as race, age, or exposures. In some series, lesions that present in infancy have a slight male preponderance [6-9]. although others found no gender predilection [10-11].Congenital cvstic adenomatoid malformations were divided into three major types based upon the size of the cysts and their cellular characteristics (predominantly bronchial, bronchiolar, or bronchiolar/alveolar duct cells)[1.2.12]. Under this classification scheme, more than 65 percent of CPAMs were type 1, type 2 comprised 20 to 25 percent, and type 3 comprised 8 percent [1,2].

In the present classification scheme these congenital cystic lung lesions are now called congenital pulmonary airway malformations (CPAM), and two additional types (0 and 4) were added. Type 0 arises from the trachea, and type 4 lesions have alveolar/distal acinar origins [13-15]. Each type of CPAM has distinct pathologic characteristics [12-15].

The presentation of congenital pulmonary airway malformation (CPAM) is variable. Many are identified by routine prenatal ultrasound examination. Affected newborns

can present with signs and symptoms of respiratory distress or be asymptomatic.

CPAMs presenting prenatally are classified by their ultrasound findings and gross anatomy [16.17]. Microcystic lesions consist of cysts <5 mm in diameter and appear echogenic and solid, while macrocystic lesions contain one or more cysts >5 mm in diameter.

Prenatal magnetic resonance imaging (MRI) may help distinguish CPAM from congenital diaphragmatic hernia (CDH) or other less common lesions. In one series, 16 of 18 patients with fetal lung masses were diagnosed as CPAM by ultrasound [18]. However, MRI imaging confirmed nine of the lesions to be CPAM. three were CDH. two were bronchopulmonary sequestrations (BPS), and one each was a foregut cyst, lung atresia, tracheal atresia, and bronchial stenosis.

Poor prognostic signs include large CPAM size, bilateral lung involvement, polyhydramnios, and mediastinal shift [19]. However, there are no reliable criteria for determining which lesions will grow and result in hydrops versus those that will stabilize or regress.

Approximately 25 percent of infants with CPAM detected prenatally also have other structural anomalies; most of these cases are associated with type 2 CPAM [20]. In patients with such anomalies, a fetal karyotype should be obtained, although CPAMs typically are not associated with chromosomal abnormalities.

The management of congenital pulmonary airway malformation (CPAM) depends on whether the patient has respiratory distress or is asymptomatic.

In symptomatic patients, CPAM is treated by surgical resection [12.21-25]. Resection is frequently required in newborns with significant respiratory distress, but is often done electively in older children who present with less acute symptoms. In older children, resection is usually performed to prevent recurrent infection and to eliminate concerns regarding malignancy.

In asymptomatic patients, surgical resection for all patients with bilateral or multifocal cysts or a family history of pleuropulmonary blastoma (PPB)-associated conditions is recommended. Also suggest surgical resection of lung cysts in infants or children without these features is suggested, but surveillance with serial CT scans is a reasonable alternative.[26]

The most common complication of congenital pulmonary airway malformation (CPAM) is recurrent pulmonary infection. In some cases, this may be the presenting sign. A rare complication is spontaneous hemopneumothorax [27]. The development of malignancy in some patients with previously unrecognized CPAM, while rare, is another reason for the recommendation to resect the lesions, even in asymptomatic patients.

We here reported two infant with CCAM who behaves like chronic lung disease. To the best of our knowledge, this is the second report from Sudan as the first reported case was done by Sirageldin MK Abdel Rahman et al 2013.[28]

REFERENCES

1. Stocker JT, Drake RM, Madewell JE. Cystic and congenital lung disease in the newborn. Perspect Pediatr Pathol 1978; 4:93.

2. Landing BH, Dixon LG. Congenital malformations and genetic disorders of the respiratory tract (larynx, trachea, bronchi, and lungs). Am Rev Respir Dis 1979; 120:151.

3. Kravitz RM. Congenital malformations of the lung. Pediatr Clin North Am 1994; 41:453.

4. Albers GM, Wood RE. Update in the diagnosis and management of congenital malformations of the airway and lung. Clin Pulm Med 1995; 2:368.

5. Shanti CM, Klein MD. Cystic lung disease. Semin Pediatr Surg 2008; 17:2.

6. De Santis M, Masini L, Noia G, et al. Congenital cystic adenomatoid malformation of the lung: antenatal ultrasound findings and fetal-neonatal outcome. Fifteen years of experience. Fetal Diagn Ther 2000; 15:246.

7. Takeda S, Miyoshi S, Inoue M, et al. Clinical spectrum of congenital cystic disease of the lung in children. Eur J Cardiothorac Surg 1999; 15:11.

8. Pinter A, Kalman A, Karsza L, et al. Long-term outcome of congenital cystic adenomatoid malformation. Pediatr Surg Int 1999; 15:332.

9. Evrard V, Ceulemans J, Coosemans W, et al. Congenital parenchymatous malformations of the lung. World J Surg 1999; 23:1123.

10. Nishibayashi SW, Andrassy RJ, Woolley MM. Congenital cystic adenomatoid malformation: 1 30-year experience. J Pediatr Surg 1981; 16:704.

11. Nuchtern JG, Harberg FJ. Congenital lung cysts. Semin Pediatr Surg 1994; 3:233.

12. Stocker JT, Madewell JE, Drake RM. Congenital cystic adenomatoid malformation of the lung. Classification and morphologic spectrum. Hum Pathol 1977; 8:155.

13. Stocker JT. Congenital pulmonary airway malformation - a new name for and an expanded classification of congenital cystic adenomatoid malformation of the lung. Histopathology 2002; 41:424.

14. Stocker JT. Congenital and developmental diseases. In: Pulmonary Pathology, Dail DH, Hammer SP (Eds), Springer, New York 1994. p.174. 15. van Koningsbruggen S, Ahrens F, Brockmann M, et al. Congenital cystic adenomatoid malformation type 4. Pediatr Pulmonol 2001; 32:471.

16. Adzick NS, Harrison MR, Glick PL, et al. Fetal cystic adenomatoid malformation: prenatal diagnosis and natural history. J Pediatr Surg 1985; 20:483.

17. Adzick NS, Harrison MR, Crombleholme TM, et al. Fetal lung lesions: management and outcome. Am J Obstet Gynecol 1998; 179:884.

18. Hubbard AM, Adzick NS, Crombleholme TM, et al. Congenital chest lesions: diagnosis and characterization with prenatal MR imaging. Radiology 1999; 212:43.

19. Duncombe GJ, Dickinson JE, Kikiros CS. Prenatal diagnosis and management of congenital cystic adenomatoid malformation of the lung. Am J Obstet Gynecol 2002; 187:950.

20. Miller RK, Sieber WK, Yunis EJ. Congenital adenomatoid malformation of the lung. A report of 17 cases and review of the literature. Pathol Annu 1980; 15:387.

21. Schwartz MZ, Ramachandran P. Congenital malformations of the lung and mediastinum--a quarter century of experience from a single institution. J Pediatr Surg 1997; 32:44.

22. Al-Bassam A, Al-Rabeeah A, Al-Nassar S, et al. Congenital cystic disease of the lung in infants and children (experience with 57 cases). Eur J Pediatr Surg 1999; 9:364.

23. Shanmugam G, MacArthur K, Pollock JC. Congenital lung malformations--antenatal and postnatal evaluation and management. Eur J Cardiothorac Surg 2005; 27:45.

24. Duan M, Wang L, Cao Y, et al. Results of surgical treatment of congenital cystic lung disease. Thorac Cardiovasc Surg 2005; 53:61.

25. Stanton M, Davenport M. Management of congenital lung lesions. Early Hum Dev 2006; 82:289.

26. Christopher M Oermann, "Joseph A Garcia-Prats, Alison G Hoppin, ; Congenital pulmonary airway (cystic adenomatoid) malformation: UpToDate:Topic 6346 Version 10.0.

27. Lee SC, Cheng YL, Yu CP. Haemopneumothorax from congenital cystic adenomatoid malformation in a cryptorchidism patient. Eur Respir J 2000; 15:430.

28. Sirageldin MK Abdel Rahman et al; Congenital cystic adenamatoid malformation: A case report: Sudan J Paediatr. 2013; 13(2): 57–60.